WESTBRIDGE ONCOLOGY IMAGING

CT / MRI Tumor Assessment Report

Patient ID	SUBJ004
Study ID	KLIN-ONC-DEMO-001
Visit	Week 48
Accession	ONC-004-WEEK_48
Exam date	10-Dec-2026
Report date	11-Dec-2026
Exam	CT chest/abdomen/pelvis with contrast
Indication	Metastatic ovarian carcinoma; protocol tumor assessment per RECIST 1.1
Ordering provider	Investigator, Oncology Site



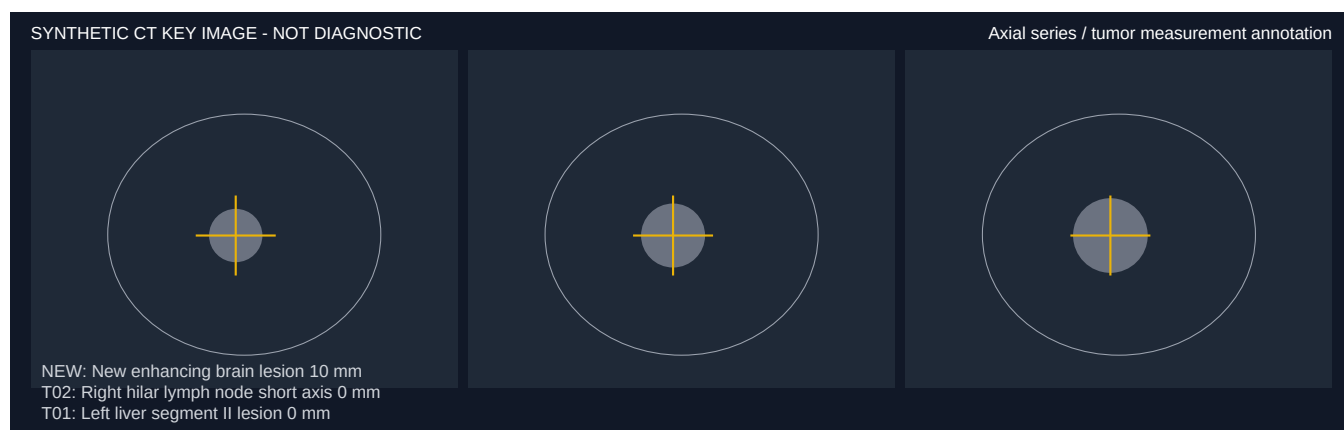

Technique

CT imaging of the chest, abdomen, and pelvis was performed following standard oncology protocol acquisition. Multiplanar reformats were reviewed. Measurements are reported in millimeters.

Comparison

Compared with prior protocol tumor assessment and baseline lesion map.

Findings - Target Lesions

Lesion ID	Anatomic description	Size	Unit	Status
T01	Left liver segment II lesion	0	mm	PRESENT
T02	Right hilar lymph node short axis	0	mm	PRESENT

Target lesion sum for this assessment: 0 mm.

Findings - Non-target and New Lesions

Lesion ID	Description	Status	Progression/new lesion comment
NT01	Malignant ascites	ABSENT	No
NEW01	New enhancing brain lesion 10 mm	PRESENT	New lesion

Impression

Protocol follow-up assessment for SUBJ004 at Week 48.

Target lesion sum is 0 mm.

A new measurable lesion is described in this exam.

Non-target disease: NT01 absent.

Investigator RECIST Worksheet Entry

Field	Entered value
Response criteria	RECIST 1.1
Target lesion response	CR
Non-target lesion response	CR
New lesion response	NEW LESION PRESENT
Overall response	PD
Accepted by investigator	Yes

Extraction target for demo

Expected extraction: subject_id, visit, assessment_date, method, lesion_id, lesion_category, lesion_description, measurement_value, measurement_unit, lesion_status, non_target_status, new_lesion_present, RECIST response fields. Maps primarily to TU, TR, and RS.